# Peertechz



JOURNAL OF Neurology, Neurological Science and Disorders

# Rasha Mokhtar Abdelkareem<sup>1\*</sup>, Afaf T Elnashar<sup>1</sup>, Khaled Nasser Fadle<sup>2</sup> and Eman MS Muhammad<sup>1</sup>

<sup>1</sup>Department of Pathology, Sohag University, Egypt <sup>2</sup>Department of Neurosurgery, Sohag University, Egypt

Received: 18 October, 2019 Accepted: 30 October, 2019 Published: 31 October, 2019

\*Corresponding author: Rasha Mokhtar Abdelkareem, Department of Pathology, Sohag University, Egypt, E-mail: elnasharafaf@yahoo.com

Keywords: Nestin; Cancer stem cell; Gliomas

https://www.peertechz.com

( Check for updates

# **Research Article**

# Immunohistochemical Expression of Nestin as Cancer Stem Cell marker in Gliomas

ISSN: 2641-2950

#### Abstract

**Background:** Gliomas represent the most frequent primary tumors of central nervous system (CNS), contributing to more than half of the incidence of brain tumors. Cancer stem cell markers (CSC) identify a group of patients at high risk for progression. Nestin is an intermediate filament (IF) protein was first described as a neural stem cell/progenitor cell marker. Nestin-positive neuroepithelial stem cells are detected in the subventricular zone of the human adult brain and they remain mitotically active throughout adulthood. The expression of Nestin in gliomas has been suggested to be related to dedifferentiation, improved cell motility, invasive potential and increased malignancy. This study aims to investigate Nestin immunohistochemical expression in different types of glioma and its correlation with different clinicopathological parameters.

Materials and Methods: Nestin immunostaining was studied in 60 specimens of glioma using avidinbiotin peroxidase method.

**Results:** Nestin was strongly expressed in 11/60 (18.33%), moderately expressed in 29/60 (48.33%) and weekly expressed in 15/60 (25%) of studied gliomas. A significant positive correlation was found between Nestin expression and histologic type (p< 0.001) and increasing grade of gliomas (p< 0.001).

**Conclusion:** Increased Nestin expression is correlated with tumor progression, increasing grade, and poor prognostic parameter of glioma. Nestin is a useful marker for detection of CSC in high-grade glioma which is responsible for resistance to chemo-radiotherapy and may serve as a predictor for patient outcomes.

# Abbreviation

CNS: Central Nervous System; CSC: Cancer Stem Cell; IHC: Markers Immunohistochemistry; IRS: Immunoreactive Score

# Introduction

Gliomas are the most common brain tumors, contributing to more than half of the incidence of brain tumors [1]. They comprise a heterogeneous group of neuroectodermal tumors that arise from the glia cells that may give rise to astrocytomas, oligodendrogliomas, and ependymomas, respectively. In recent years, advances in the understanding of low-grade glioma (LGG) biology have driven new paradigms in molecular markers, diagnostic imaging, operative techniques and technologies, and adjuvant therapies. Taken together, these developments are collectively pushing the envelope toward improved quality of life and survival [2].

Gliomas are responsible for approximately 13,000 cancer-

related deaths in the United States each year [3]. In Egypt, CNS neoplasms represent 1–2% of all human neoplasms with high grade gliomas being the most common types [4].

Glioma develops through dedifferentiation of cells constituting the mature brain. However, a series of studies has reported the close involvement of Cancer stem cells (CSCs) in the mechanism of the development of glioma [5].

The search for prognostic and predictive biomarkers in gliomas is an area of considerable interest because patients respond differently to treatment and have different prognosis [6]. Some researchers suggest that tumor biology and resistance to treatment are closely connected to the existence of CSCs [7].

The importance of CSCs for estimating the prognosis of patients with glioma has therefore been widely investigated using several markers closely related to the presence of these cells [8].

047

The CSCs are responsible for resistance of glioblastomas multiform (GBM) to radiotherapy and chemotherapy, thereby contributing to poor survival of these patients [9].

The importance of CSCs in estimating the prognosis of patients with gliomas has therefore been widely investigated using several markers closely related to the presence of these cells [10].

Nestin is a class VI intermediate filament (IF) protein that was first described as a neural stem/progenitor cell marker [11]. Neuroepithelial stem cells can differentiate into neurons, oligodendrocytes, and astrocytes, and Nestin has been shown to be down-regulated completely disappeared during such differentiation [12]. An investigation of Nestin as a cell surface marker of CSCs showed that the efficiency of diagnosis and treatment of brain malignancies can be ameliorated by determining these cell surface markers [13].

# **Patients and Methods**

#### **Tissue samples**

Formalin-fixed, paraffin-embedded brain tumor tissue blocks from sixty patients were selected prospectively from specimens that were delivered to Pathology Laboratory from Neurosurgery Department, Faculty of Medicine, Sohag University during the period from January 2016 to July 2018. The research was approved from the ethical committee. Gliomas were graded in accordance with the WHO, 2016 grading system, based on specific histopathological characteristics such as cellularity, nuclear atypia, mitotic activity, microvascular proliferation and necrosis.

### Immunohistochemistry

After evaluating Hematoxylin and Eosin stained slides, serial sections from each block were used for Immunohistochemistry (IHC) of Nestin using avidin biotin peroxidase complex method. A dilution of 1:150 from Mouse monoclonal antibody against human Nestin (Clone 10C2, Cat. # GTX30671, Gene Tex) was used.

#### Scoring of immunoreactions and statistical analyses

Nestin expression appeared as brownish cytoplasmic staining. The immunoreactive score (IRS) was determined by multiplying an estimate of the percentage of the immunoreactive cells (Proportion score; PS) with an estimate of the staining intensity (intensity score; IS) according to Arai et al, 2012 [14]. A proportion score was defined as the percentage of positively stained cells: 0= negative, <30% positive tumor cells (+), 30%-60% positive tumor cells (++), >60% positive tumor cells (+++). An intensity score was defined as the staining intensity of positive tumor cells: No staining=0, Weak staining=1, Medium staining=2, Strong staining=3. An IRS of 1-3 was considered weak, 4 and 6 was moderate and 9 was considered strong.

## **Statistical analysis**

Data was analyzed using SPSS program version 17.0.

Quantitative data was expressed as means ± standard deviation, median and range. Qualitative data was expressed as number and percentage. The data were tested for normality using Shapiro-Wilk test. The nonparametric Mann–Whitney test, Kruskal–Wallis test and Spearman's correlation were used for data which wasn't normally distributed. P value <0.05 was considered statistically significant and <0.001 was considered highly significant.

# **Results**

The age range of the studied patients was wide 1.5–72 years, with mean±SD was 38.23±22.41 years, the median age was 44 years. The male to female ratio was 1.14:1. The representative H&E stained sections of the collected 60 specimens of gliomas were evaluated according to the WHO classification [15], into the following histological types:

Seven 7/60 (11.7%) cases were pilocytic astrocytoma, twenty-one 21/60 (35%) cases diffuse astrocytoma, five 5/60 (8.3%) cases ependymoma, five 5/60 (8.33%) cases oligodendroglioma, nine 9/60 (15%) cases anaplastic astrocytoma, two 2/60 (3.33%) cases anaplastic ependymoma, and eleven 11/60 (18.33%) cases glioblastoma multiform. Glioma was graded according to the WHO grading system [15], into four grades according histological finding

Seven cases (7/60; 11.7%) grade I; with low cellularity and no mitosis or necrosis. Thirty-one cases (31/60; 51.67%) grade II; with moderate cellularity, pleomorphism and nuclear atypia. Eleven cases (11/60; 18.33%) grade III; featuring high cellularity, nuclear atypia and brisk mitotic activity. Eleven cases (11/60; 18.33%) grade IV; featuring high cellularity, pleomorphism, brisk mitosis, microvascular proliferation and geographic necrosis. Nestin expression appeared as brownish cytoplasmic staining. Nestin expression varied among different types and grades of gliomas (Table 1). Nestin was expressed in 55/60 (91.7%) of studied glioma; being weakly expressed in 15/60 (25%), moderately expressed in 29/60 (48.33%) and strongly expressed in 11/60 (18.33%) of the studied cases. There was significant correlation between Nestin expression and both histological type (p <0.001), and tumor grade (p <0.001) (Graphs 1,2). However, there is no statistical correlation between Nestin expression and age, sex of the patients, tumor size or tumor site (Figure 1).

# **Disscussion**

Our study included 60 specimens of gliomas investigated for Nestin expression. The IRS of Nestin was studied in relation to clinicopathological variables (age, sex, tumor site, size, histological types and tumor grade). This study revealed that Nestin was expressed in about 55/60 (91.7%) of gliomas. This expression was strong in 11/60 (18.33%); 8/60 (13.33%) glioblastoma multiform, and 3/60 (5%) anaplastic astrocytoma. Nestin was moderately expressed in 29/60 (48.33%) of studied gliomas; 15/60 (25%) diffuse astrocytoma, 2/60 (3.33%) ependymoma, 6/60 (10%) anaplastic astrocytoma, 2/60 (3.33%) anaplastic ependymoma, 3/60 (5%) glioblastoma multiform and 1/60 (1.7%) pilocytic astrocytoma. Finally, week Nestin expression was noticed in 15/60 (25%) of studied gliomas; 3/60

Citation: Abdelkareem RM, Elnashar AT, Fadle KN, Muhammad EMS (2019) Immunohistochemical Expression of Nestin as Cancer Stem Cell marker in Gliomas. J Neurol Neurol Sci Disord 5(1): 047-051. DOI: https://dx.doi.org/10.17352/jnnsd.000033

048

Table 1: Correlation betw	veen Nestin express	sion and the studied	cliniconathological	narameters
able 1. Conclation betw	ween wesun express	sion and the studied	cinicopatitological	parameters.

Olivias nothelegical	NO of cases	Nestin expression				
Clinico-pathological Parameter		Negative IRS (5 cases)	Weak IRS (15cases)	Moderate IRS (29 cases)	Strong IRS (11cases)	P value
Gender						
Female	28 (46.7 %)	2 (7.1%)	8 (28.6%)	15 (53.6%)	3 (10.7%)	0.678
Male	32 (53.3 %)	3 (9.4%)	7 (21.8%)	14 (43.8%)	8 (25%)	
Site						
Supra-tentorial	40 (66.7 %)	3 (7.5%)	10 (25%)	22 (55%)	5 (12.5%)	0.325
Infra-tentorial	20 (33.3 %)	2 (10%)	5 (25%)	7 (35%)	6 (30%)	
Grade						
I	7 (11.7%)	2 (28.6%)	4 (57.1%)	1 (14.3%)	0	
Ш	31 (51.7%)	3 (9.67%)	11 (35.5%)	17 (54.8%)	0	
III	11 (18.3%)	0	0	8 (72.7%)	3 (27.3%)	< 0.00
IV	11 (18.3%)	0	0	3 (27.3)	8 (72.7%)	
Histologic type	7 (11 70)			1 (1 4 000)	0	
Pilocytic astrocytoma	7 (11.7%)	2 (28.6%)	4 (57.1%)	1 (14.3%)	0	
Diffuse astrocytoma	21 (35%)	1 (4.8%)	5 (23.8%)	15 (71.4%)	0	
Anaplastic astrocytoma	9 (15%)	0	0	6 (66.7%)	3 (33.3%)	
Glioblastoma multiform	11 (18.3%)	0	0	3 (27.3)	8 (72.7%)	<0.001*
Ependymoma	5 (8.3%)	0	3 (60%)	2 (40%)	0	0.00
Anaplastic ependymoma Oligodendroglioma	2 (3.3%)	0	0	2 (100%)	0	
Anapiastic ependymorna Oligodenurogilorna	5 (8.3%)	2 (40%)	3 (60%)	0	0	

P- Value was calculated by Mann-Whitney test

\* P- value was calculated by Kruskal Wallis Test.

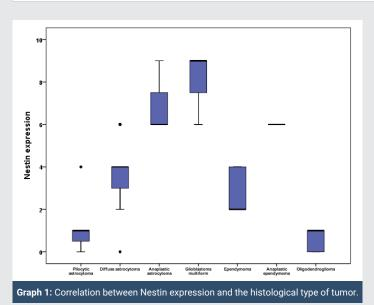

Graph 2: Correlation between Nestin expression and tumor grade.

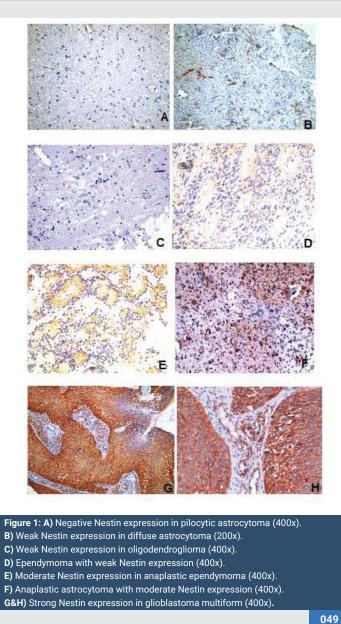

Citation: Abdelkareem RM, Elnashar AT, Fadle KN, Muhammad EMS (2019) Immunohistochemical Expression of Nestin as Cancer Stem Cell marker in Gliomas. J Neurol Neurol Sci Disord 5(1): 047-051. DOI: https://dx.doi.org/10.17352/jnnsd.000033

(5%) oligodendroglioma, 3/60 (5%) ependymoma, 4/60 (6.7%) pilocytic astrocytoma and 5/60 (8.33%) diffuse astrocytoma.

Nestin was strongly expressed in 11/60 of the studied gliomas (3/11 WHO grade III and 8/11 WHO grade IV) and moderately expressed in 29/60 (1/29 WHO grade I, 17/29 WHO grade II, 8/29 WHO grade III and 3/29 WHO grade IV). Week Nestin expression were noticed in 15/60 cases (4/15 WHO grade I and 11/15 WHO grade II).

Our results showed a significant positive correlation between Nestin expression and histological type (p < 0.001) and pathological grade of gliomas (p < 0.001). These results are in agreement with those previously reported by Strojnik et al., (2007) who found in their study that nestin was expressed in 95.8% of 87 patients which was significantly higher in highthan in low-grade tumors (P < .0001). and it was shown to be a strong prognostic marker for decreased overall survival (P = .0001) [16].

Ma et al., who confirmed that Nestin was correlated with tumor grade of the tumor in 72 cases [17], Kitai et al., found that 33 glioblastoma /65 different brain tumors cases were positive for Nestin [18], Wan et al., used tissue microarray in 283 cases of brain tumor and concluded that Nestin expression was correlated with tumor WHO Grade [19], Arai et al 2012. studied 257 cases of brain tumors and Nestin was correlated with worse overall survival (14) as well as Hatanpaa et al., [20], in 50 cases, and Lin et al., in 41 cases [21].

In contrast; a previous study by Rani et al., showed that Nestin expression was noted in both low- and high-grade gliomas and did not correlate with the grade of tumor in 16 cases of brain tumors. We suggest their results may be due to application of Rabbit polyclonal anti-human Nestin in their study in contrast to monoclonal antibody used in ours which is more specific [22].

However, contradictory to our study, Chinnaiyan et al., evaluated Nestin by tissue microarray of 156 cases of glioblastoma multiform and they found no statistically significant difference in either overall survival or progressionfree survival (PFS) [23] and Kim et al., concluded that Nestin is not a prognostic factor in 88 cases of glioblastoma multiform using immunohistochemical technique [24].

## Conclusion

Increased Nestin expression is correlated with tumor progression, increasing grade, and poor prognosis of glioma. Nestin is a useful marker for detection of CSC in high-grade glioma and may serve as a predictor for patient outcomes.

#### Recommendations

Studying the expression of Nestin on a large number of cases, different varieties of gliomas and on surgical resection margins.

Prospective studies properly powered based on this study should be undertaken to determine the significance of these findings; follow up of patients and getting enough information about response to treatment to emphasize the correlation between Nestin expression and the patient overall survival and disease outcome.

Studying the change in expression of Nestin in correlation with other CSC markers (e.g CD133) to clarify their role in glioma tumorigenesis.

## References

- Tadej S (2011) Prognostic Significance of Immunohistochemical Markers in Glioma Patients; Advances in the Biology, Imaging and Therapies for Glioblastoma, Prof. Clark Chen (Ed.), ISBN: 978-953-307 284-285. Link: http://bit.ly/34gnIO4
- Sanai N, Chang S, Berger MS (2011) Low grade gliomas in adults. J Neurosurg 115: 948-965. Link: http://bit.ly/320G6sN
- Ostrom QT, Gittleman H, Fulop J, Liu M, Blanda R, et al. (2015) CBTRUS statistical report: primary brain and central nervous system tumors diagnosed in the United States in 2008–2012. Neuro-oncol 17: iv1–iv62. Link: http://bit.ly/36luDav
- Ibrahim AS, Khaled HM, Mikhail NNH, Baraka H, Kamel H (2014) Cancer Incidence in Egypt: Results of the National Population-Based Cancer Registry Program. J Cancer Epidemiol 437971: 1-18. Link: http://bit.ly/2qd9Sgv
- Li SC, Vu LT, Ho HW, Yin HZ, Keschrumrus V, et al. (2012) Cancer stem cells from a rare form of glioblastoma multiforme involving neurogenic ventricular wall. Cancer Cell Int 12: 41. Link: http://bit.ly/2Py8Jul
- Hegi ME, Diserens AC, Gorlia T, Hamou MF, de TN, et al. (2005) MGMT gene silencing and benefit from temozolomide in glioblastoma. N Engl J Med 352: 997-1003. Link: http://bit.ly/2JDeyTP
- Bao S, Wu Q, Li Z, Sathornsumetee S, Wang H, et al. (2008) Targeting cancer stem cells through L1CAM suppresses glioma growth. Cancer Res 68: 6043-6048. Link: http://bit.ly/2NrZY2F
- Murre C (2019) Helix-loop-helix proteins and the advent of cellular diversity: 30 years of discovery. Genes & Dev 33: 6-25. Link: http://bit.ly/2N30q8A
- Dahlrot RH, Hermansen SK, Hansen S, Kristensen BW (2013) What is the clinical value of cancer stem cell markers in gliomas? Int J Clin Exp Pathol 2013 6: 334-348. Link: http://bit.ly/2Norpdl
- Zhang M, Song T, Yang L, Chen R, Wu L, et al. (2008) Nestin and CD133: valuable stem cell-specific markers for determining clinical outcome of glioma patients. J Exp Clin Cancer Res 27: 85. Link: http://bit.ly/2N34Tlz
- Ishiwata T, Matsuda Y, Naito Z (2011) Nestin in gastrointestinal and other cancers: effects on cells and tumor angiogenesis. World J Gastroenterol 17: 409-418. Link: http://bit.ly/2NtfGuh
- Dahiya S, Lee da Y, Gutmann DH (2011) Comparative characterization of the human and mouse third ventricle germinal zones. J Neuropathol Exp Neurol 70: 622-633. Link: http://bit.ly/322x9PE
- Lépinoux-Chambaud C, Eyer J (2013) Review on intermediate filaments of the nervous system and their pathological alterations. Histochem Cell Biol 140: 13-22. Link: http://bit.ly/2NvOlrH
- 14. Arai H, Ikota H, Sugawara K, Nobusawa S, Hirato J. et al. (2012) Nestin expression in brain tumors: it's utility for pathological diagnosis and correlation with the prognosis of high-grade gliomas. Brain Tumor Pathol 29: 160-167. Link: http://bit.ly/2JBagwo
- Louis DN, Ohgaki H, Wiestler OD, Cavenee WK (2016) WHO Classification of Tumors of the Central Nervous System. Revised 4th ED. Lyon: IARC. Link: http://bit.ly/2WvbJcO

050

- 16. Strojnik T, Rosland GV, Sakariassen PO, Kavalar R, Lah T (2007) Neural stem cell markers, Nestin and musashi proteins, in the progression of human glioma: correlation of Nestin with prognosis of patient survival. Surg Neurol 68: 133-143. Link: http://bit.ly/332k9uP
- Ma YH, Mentlein R, Knerlich F, Kruse ML, Mehdorn HM, et al. (2008) Expression of stem cell markers in human astrocytoma of different WHO grades. J Neurooncol 86: 31-45. Link: http://bit.ly/2NykhM6
- Kitai R, Horita R, Sato K, Yoshida K, Arishima H, et al. (2010) Nestin expression in astrocytic tumors delineates tumor infiltration. Brain Tumor Pathol 27: 17-21. Link: http://bit.ly/2PB3Lx9
- Wan F, Herold-Mende C, Campos B, Centner FS, Dictus C, et al. (2011) Association of stem cell-related markers and survival in astrocytic gliomas. Biomarkers 16: 136-143. Link: http://bit.ly/2JCyI0c
- Hatanpaa KJ, Hu T, Vemireddy V, Foong C, Raisanen JM, et al. (2014) High expression of the stem cell marker Nestin is an adverse prognostic factor in

WHO grade II-III astrocytoma and oligoastrocytomas. J Neuro oncol 117: 183-189. Link: http://bit.ly/2N35ERV

- 21. Lin A, Marchionni L, Sosnowski J, Berman D, Eberhart CG, et al. (2015) Role of Nestin in glioma invasion. World J Transl Med 4: 78-87. Link: http://bit.ly/34non0l
- 22. Rani SB, Mahadevan A, Anilkumar SR, Raju TR, Shankar SK (2006) Expression of Nestin - a stem cell associated intermediate filament in human CNS tumors. Indian J Med Res 124: 269-280. Link: http://bit.ly/2qV1Qt6
- 23. Chinnaiyan P, Wang M, Rojiani AM, Tofilon PJ, Chakravarti A, et al. (2008) The prognostic value of Nestin expression in newly diagnosed glioblastoma: report from the Radiation Therapy Oncology Group. Radiat Oncol 3: 32. Link: http://bit.ly/20xiLRH
- 24. Kim KJ, Lee KH, Kim HS, Moon KS, Jung TY, et al. (2011) The presence of stem cell marker-expressing cells is not prognostically significant in glioblastomas. Neuropathology 31: 494-502. Link: http://bit.ly/2PAP0uk

### Discover a bigger Impact and Visibility of your article publication with Peertechz Publications

#### Highlights

- Signatory publisher of ORCID
- Signatory Publisher of DORA (San Francisco Declaration on Research Assessment)
- Articles archived in worlds' renowned service providers such as Portico, CNKI, AGRIS, TDNet, Base (Bielefeld University Library), CrossRef, Scilit, J-Gate etc.
- Journals indexed in ICMJE, SHERPA/ROMEO, Google Scholar etc.
- OAI-PMH (Open Archives Initiative Protocol for Metadata Harvesting)
- Dedicated Editorial Board for every journal
- Accurate and rapid peer-review process

(https://www.peertechz.com/submission).

- Increased citations of published articles through promotions
- Reduced timeline for article publication

Submit your articles and experience a new surge in publication services

Peertechz journals wishes everlasting success in your every endeavours.

Copyright: © 2019 Abdelkareem RM, et al. This is an open-access article distributed under the terms of the Creative Commons Attribution License, which permits unrestricted use, distribution, and reproduction in any medium, provided the original author and source are credited.

051

Citation: Abdelkareem RM, Elnashar AT, Fadle KN, Muhammad EMS (2019) Immunohistochemical Expression of Nestin as Cancer Stem Cell marker in Gliomas. J Neurol Neurol Sci Disord 5(1): 047-051. DOI: https://dx.doi.org/10.17352/jnnsd.000033